血管系の構造

リンパ系の構造

血管

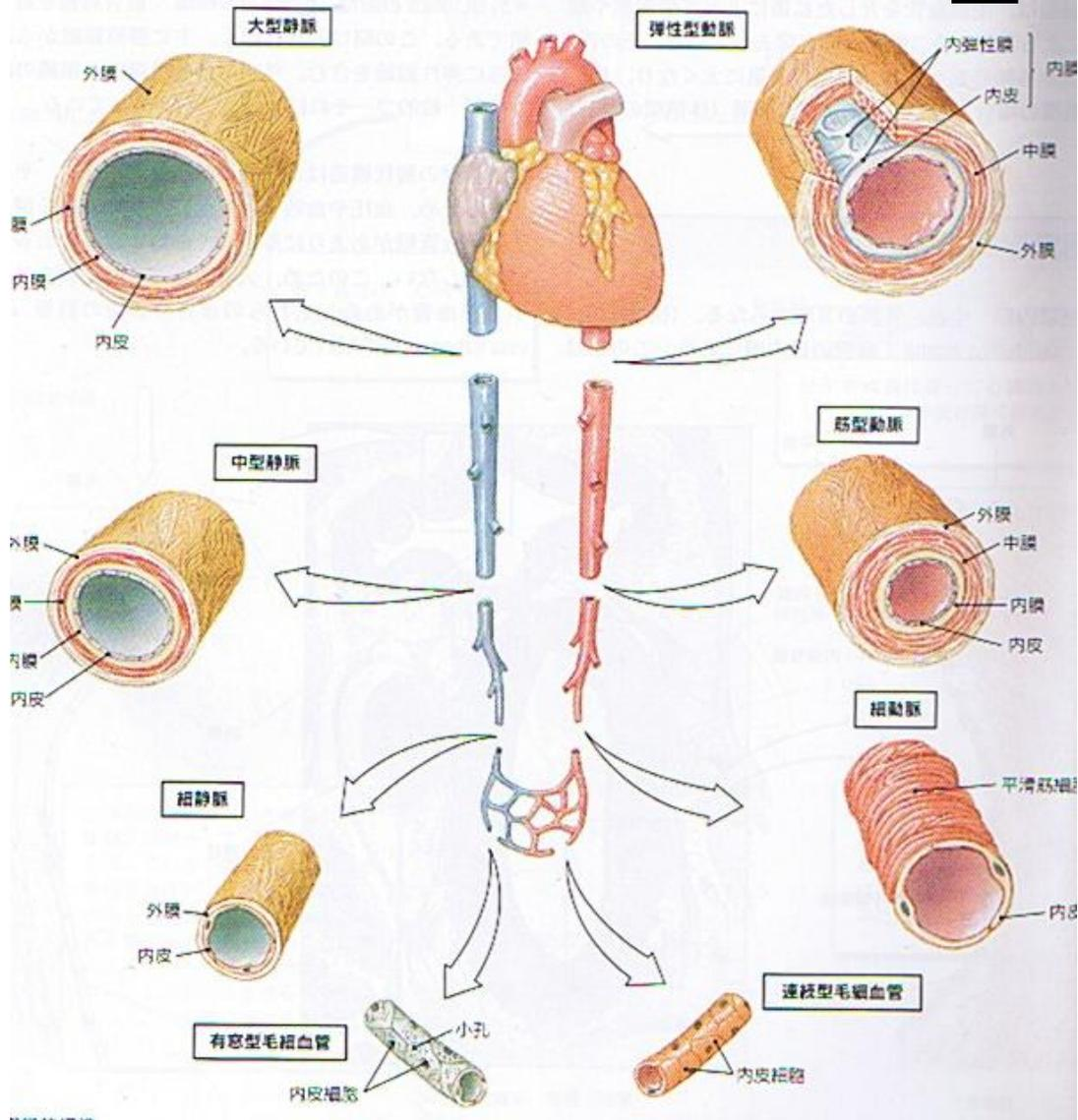

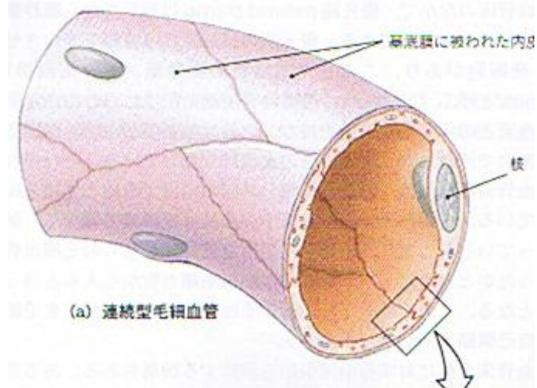

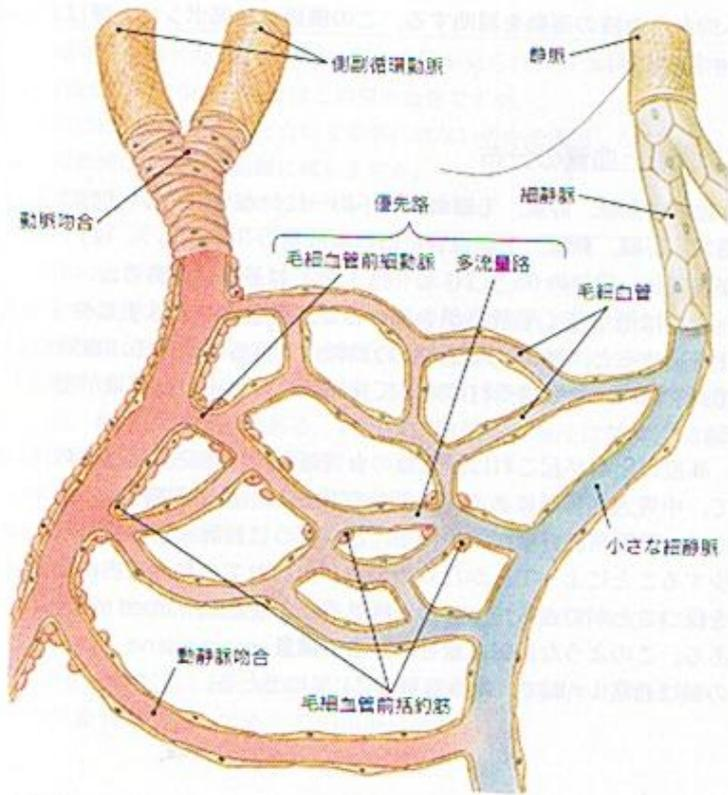

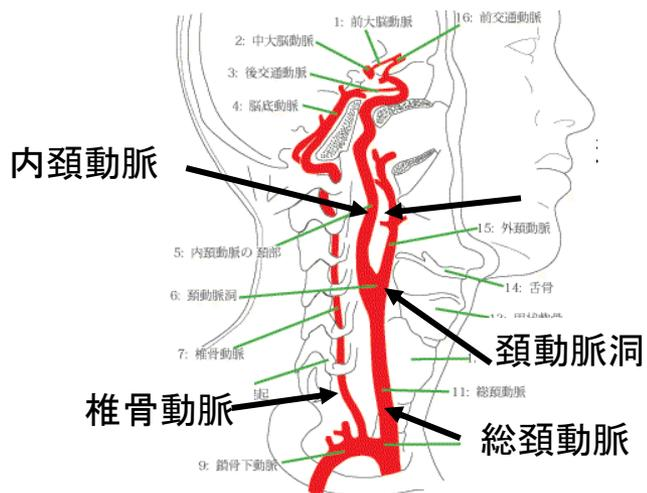

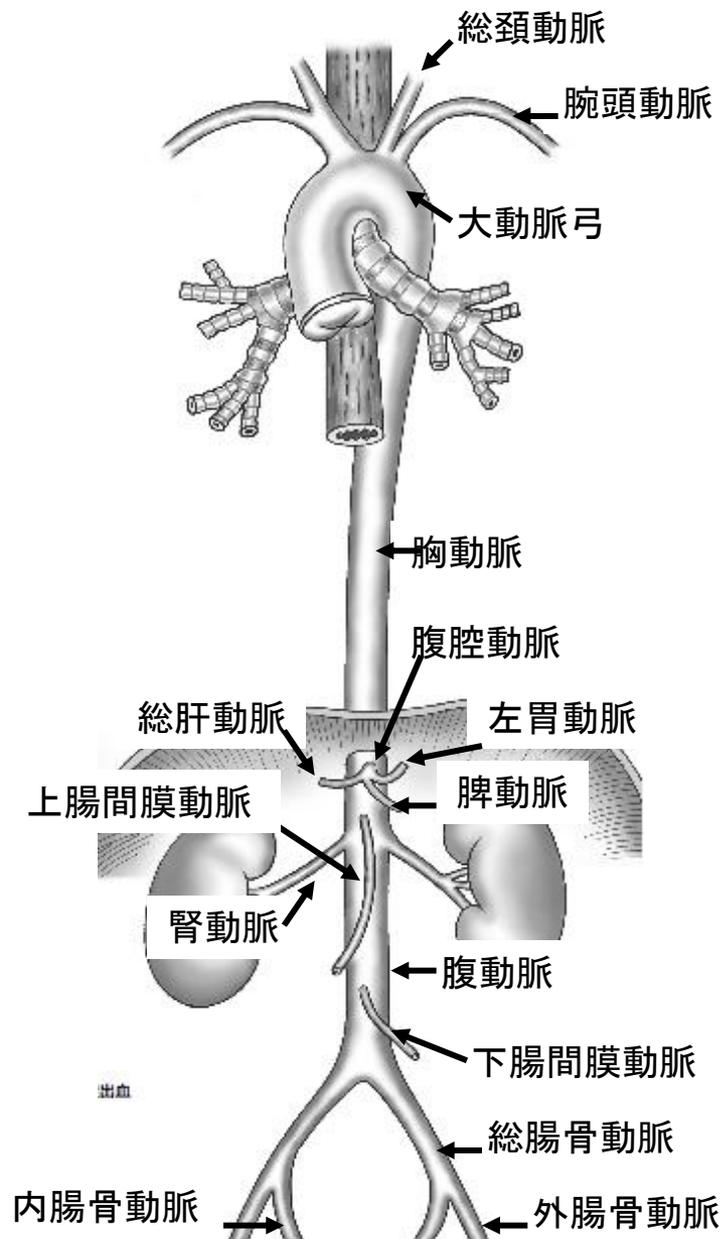

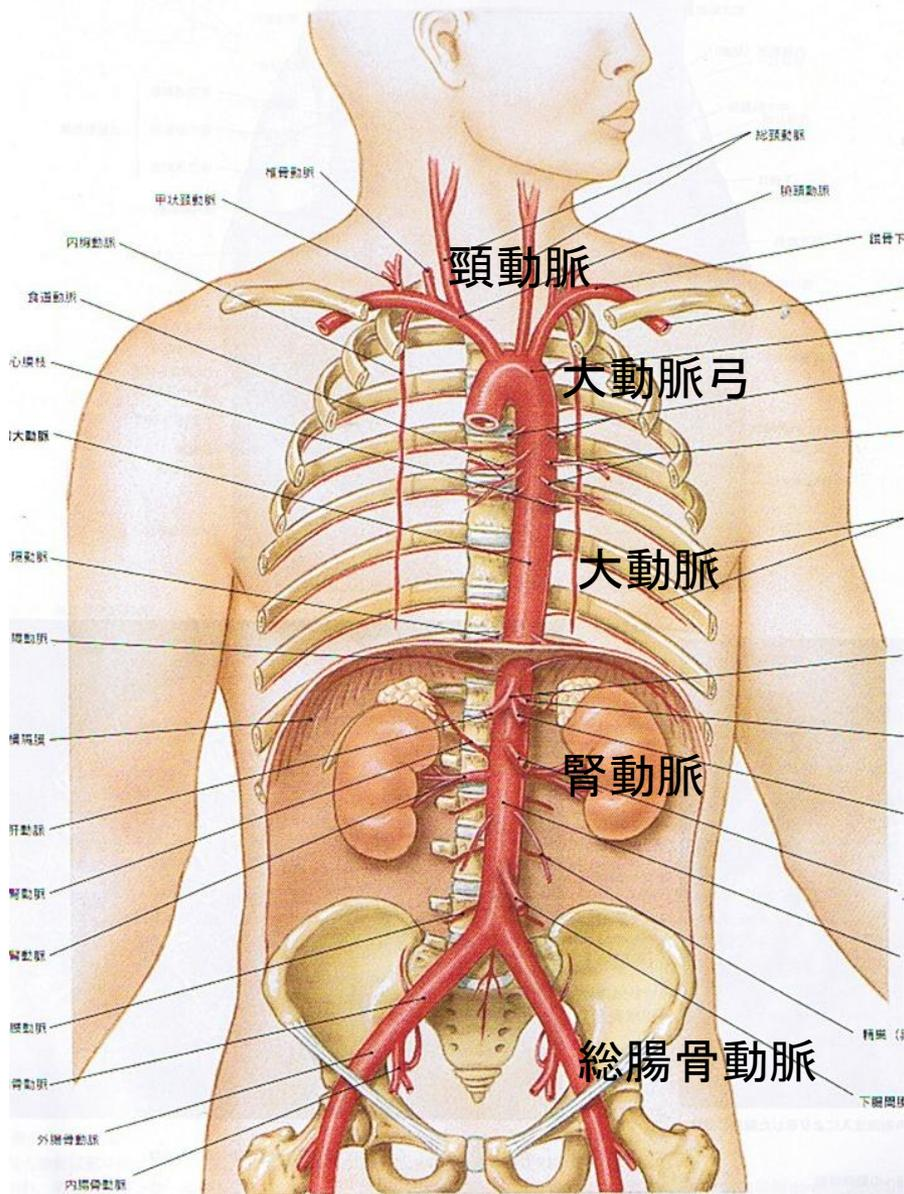

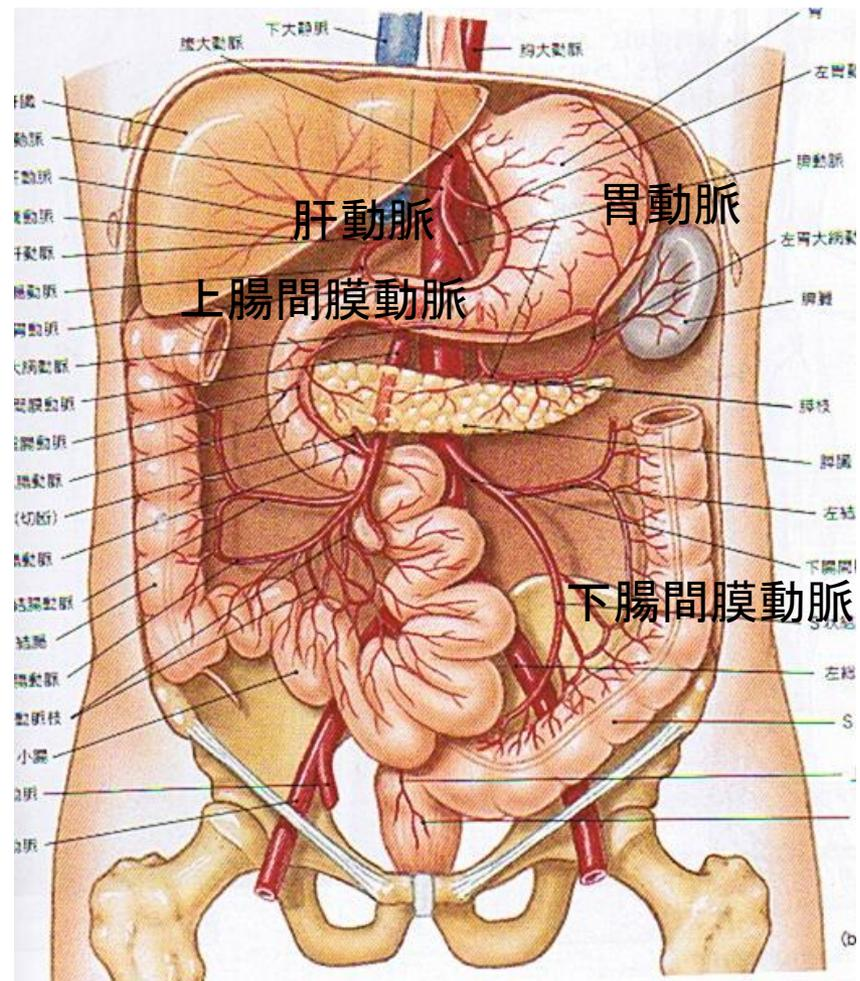

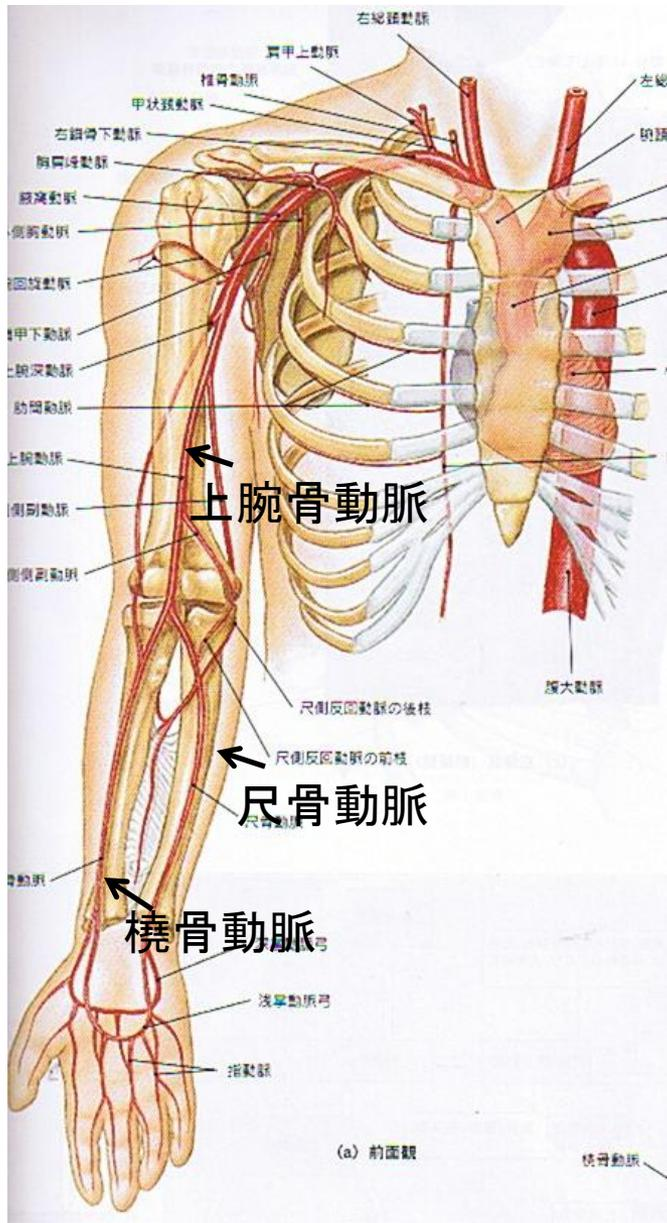

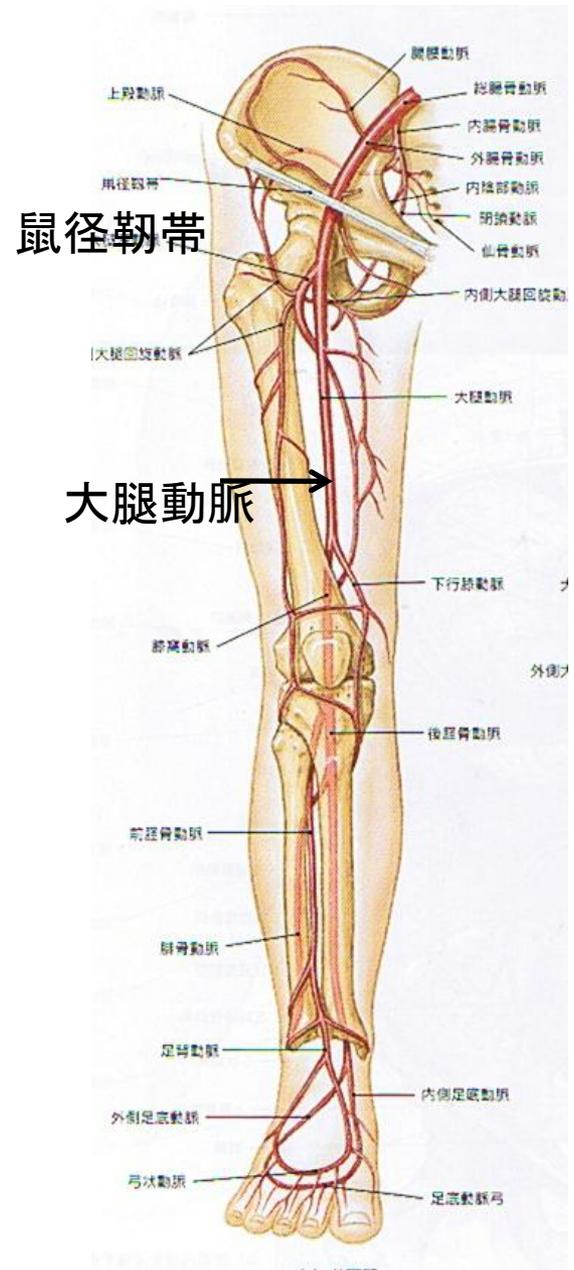

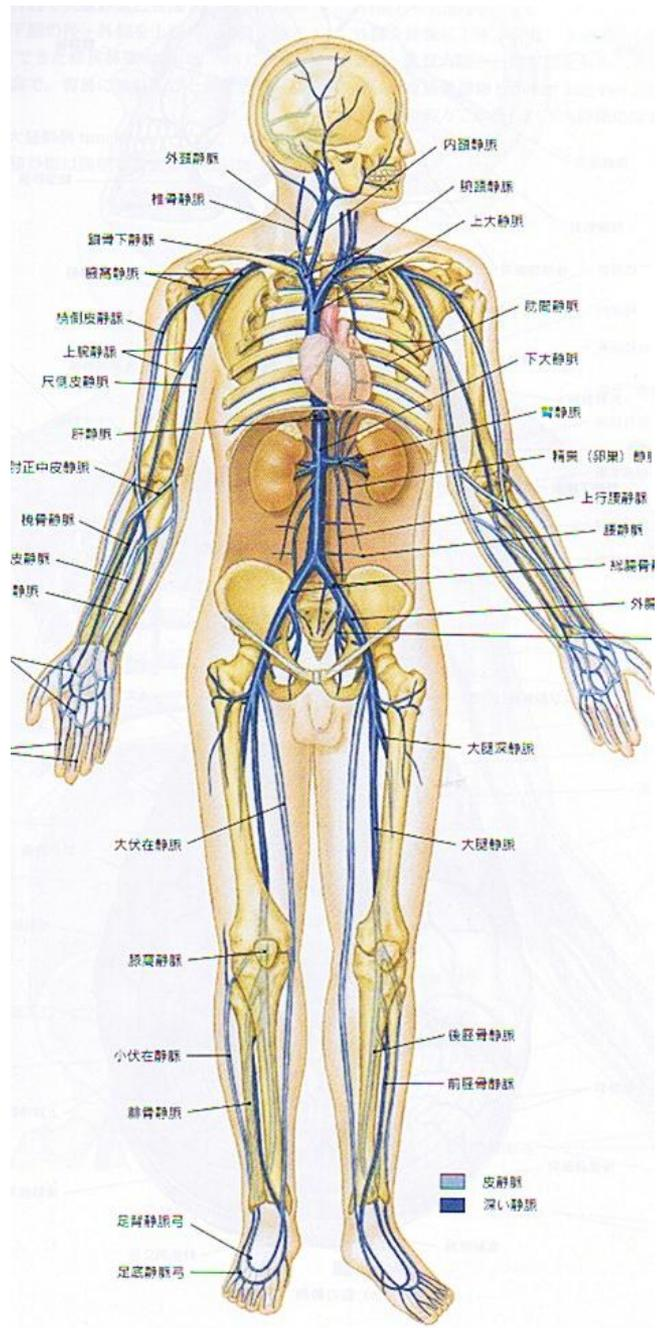

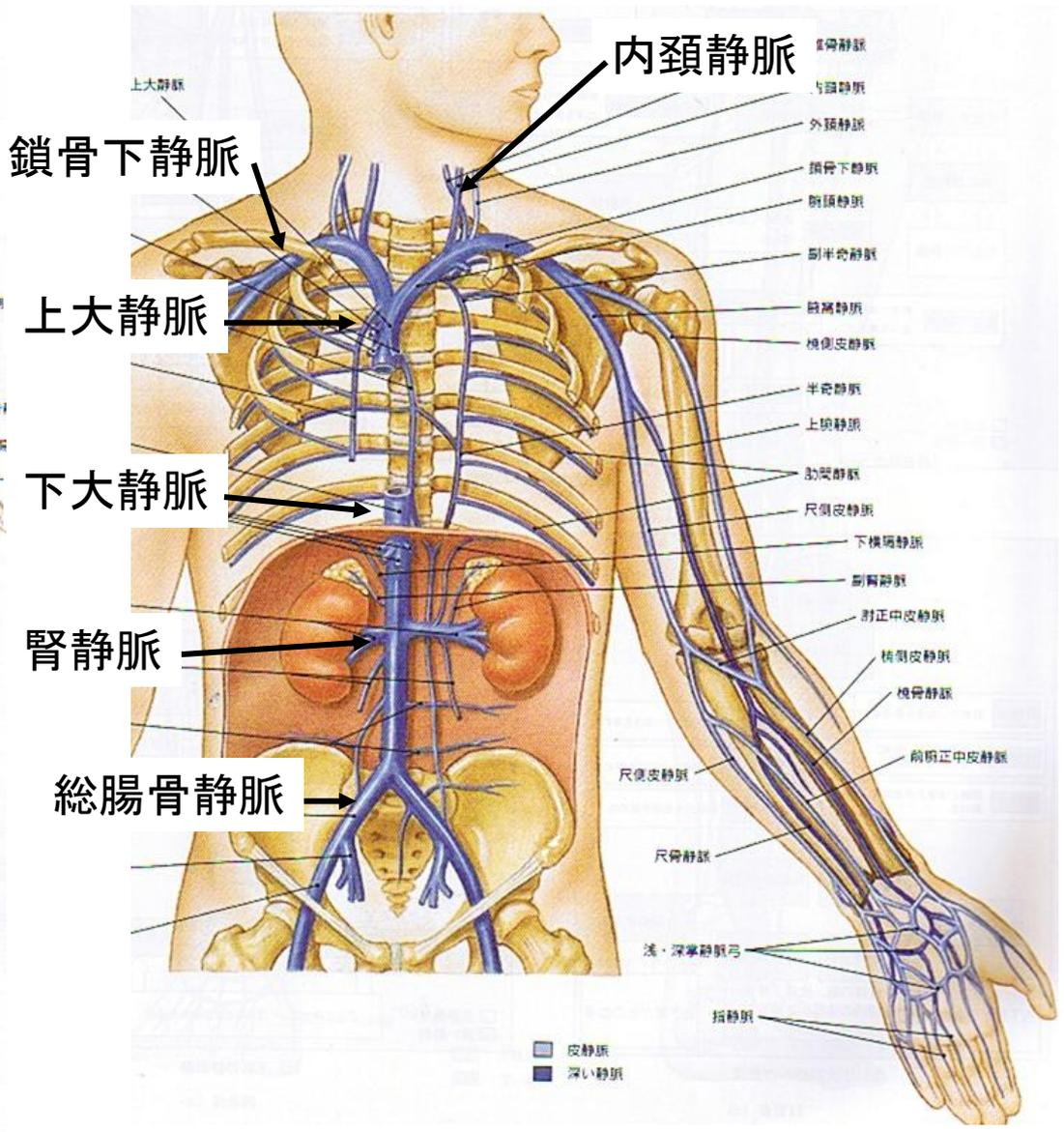

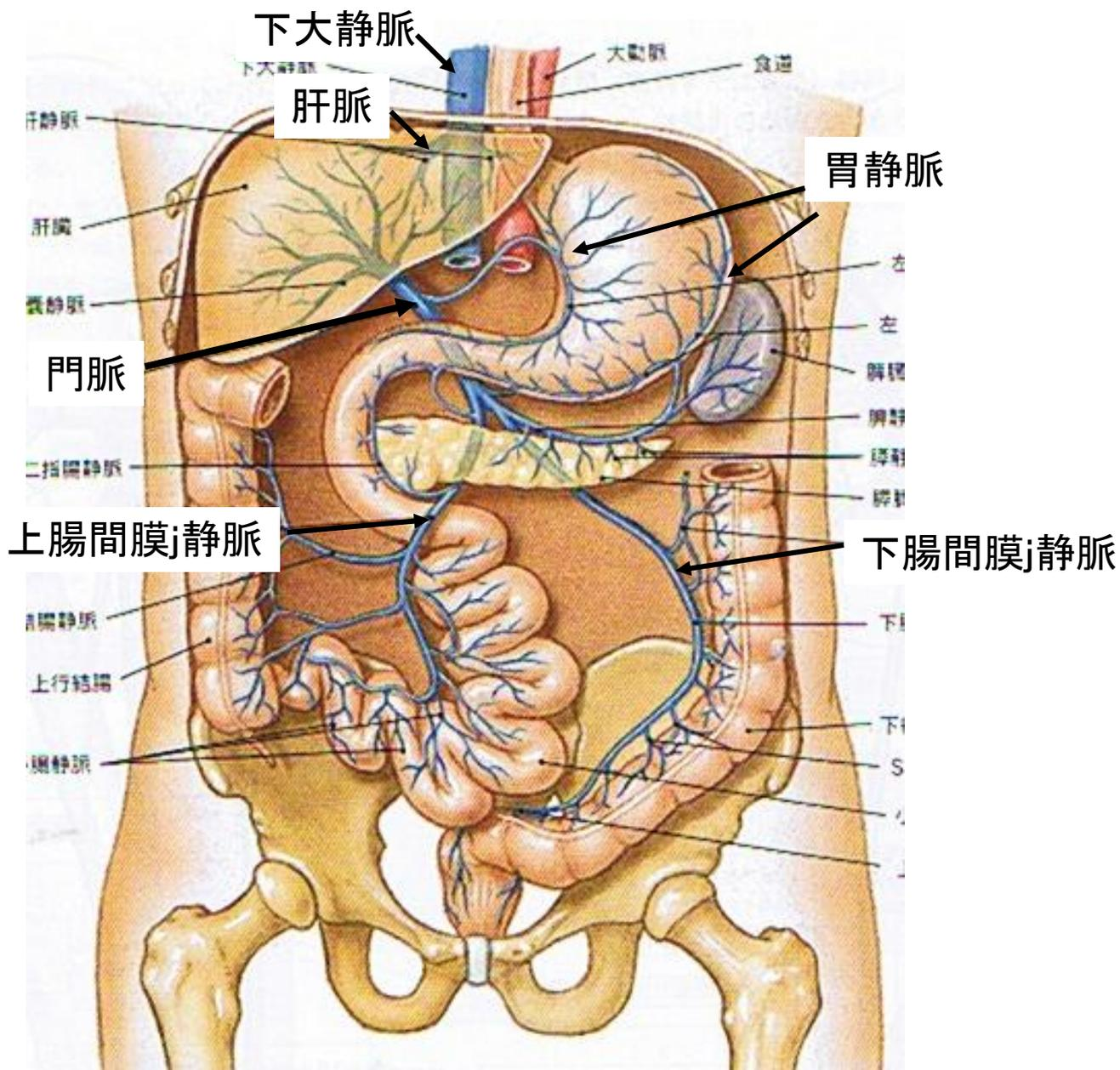

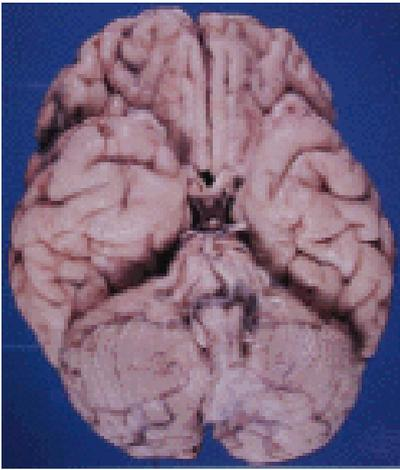

脳底部の血管



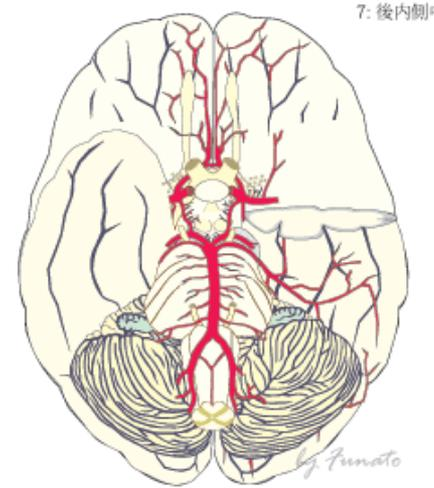

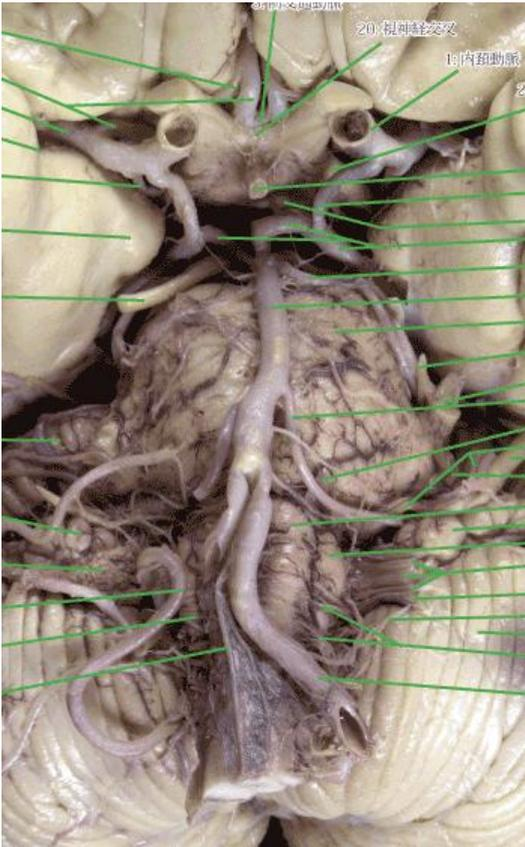

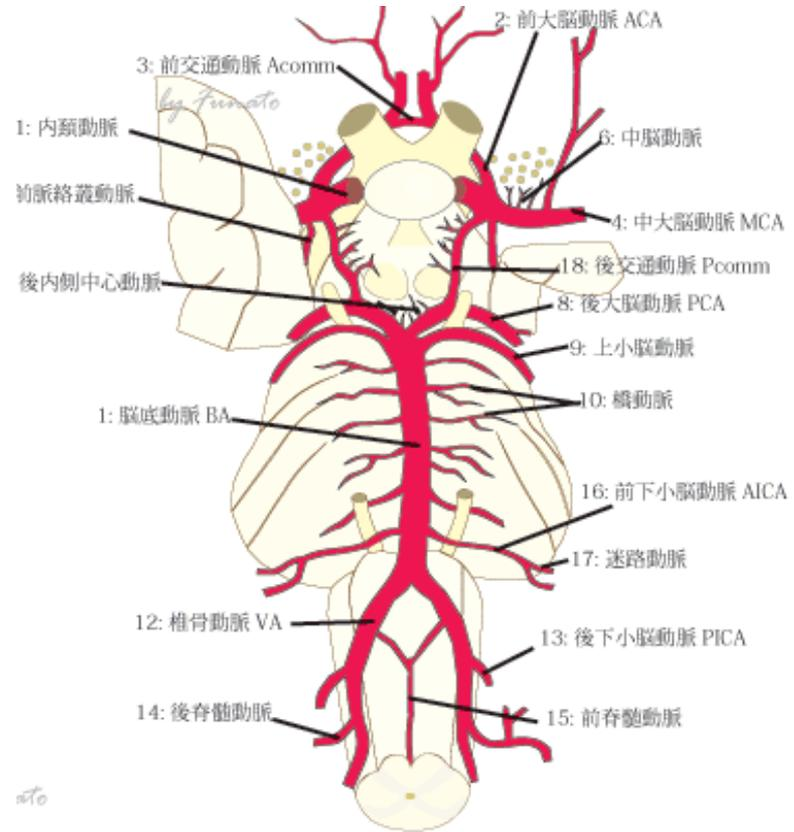

脳底動脈



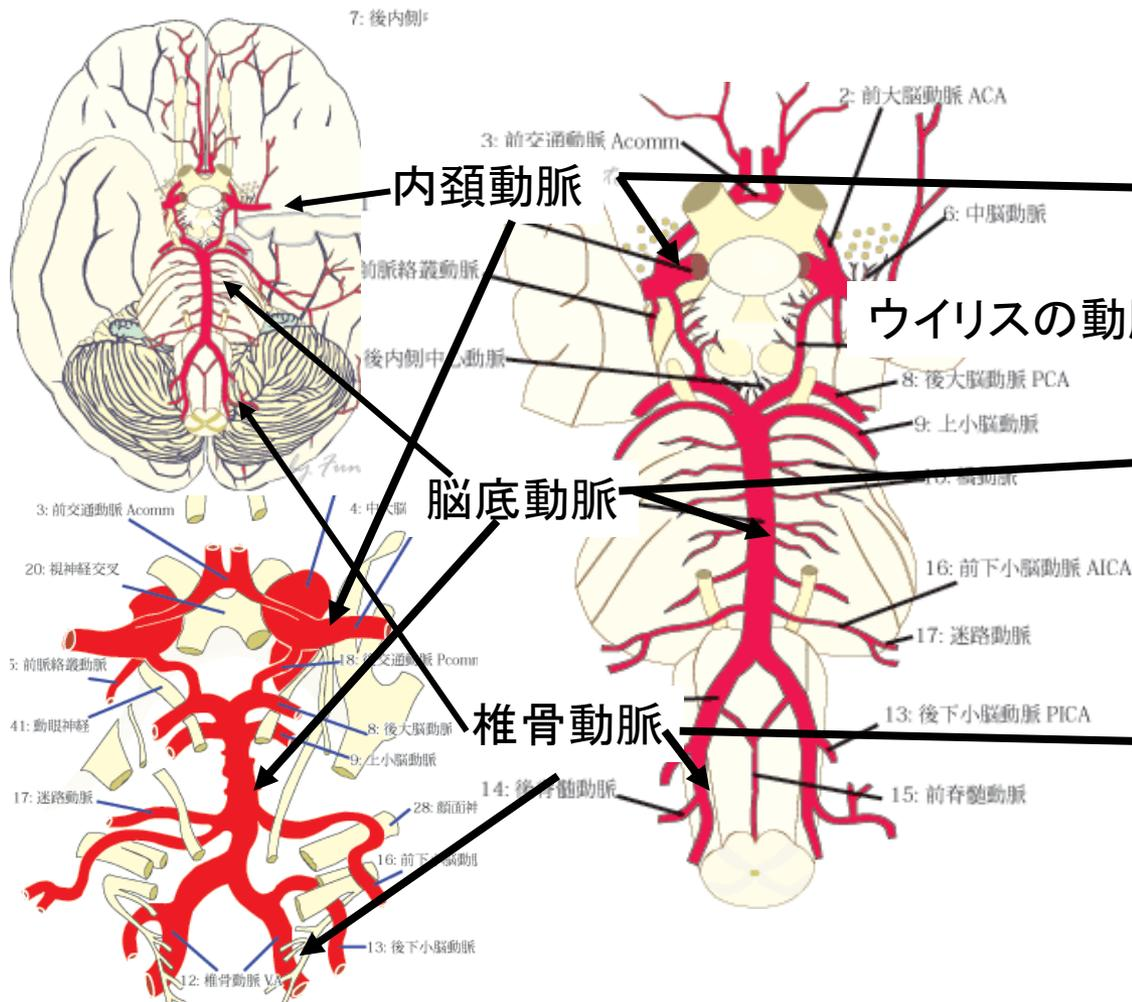

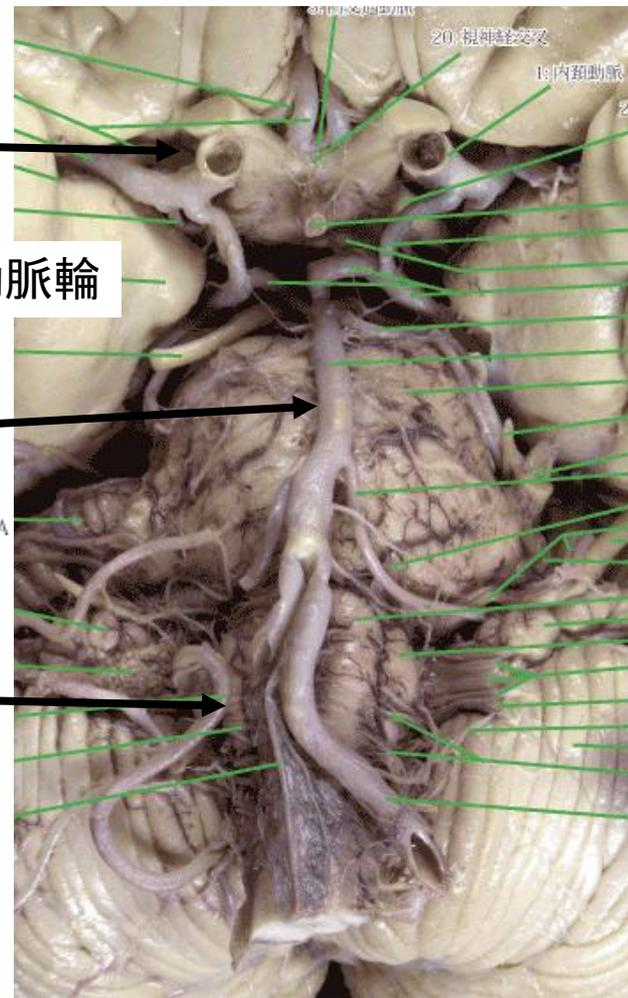

胎児循環



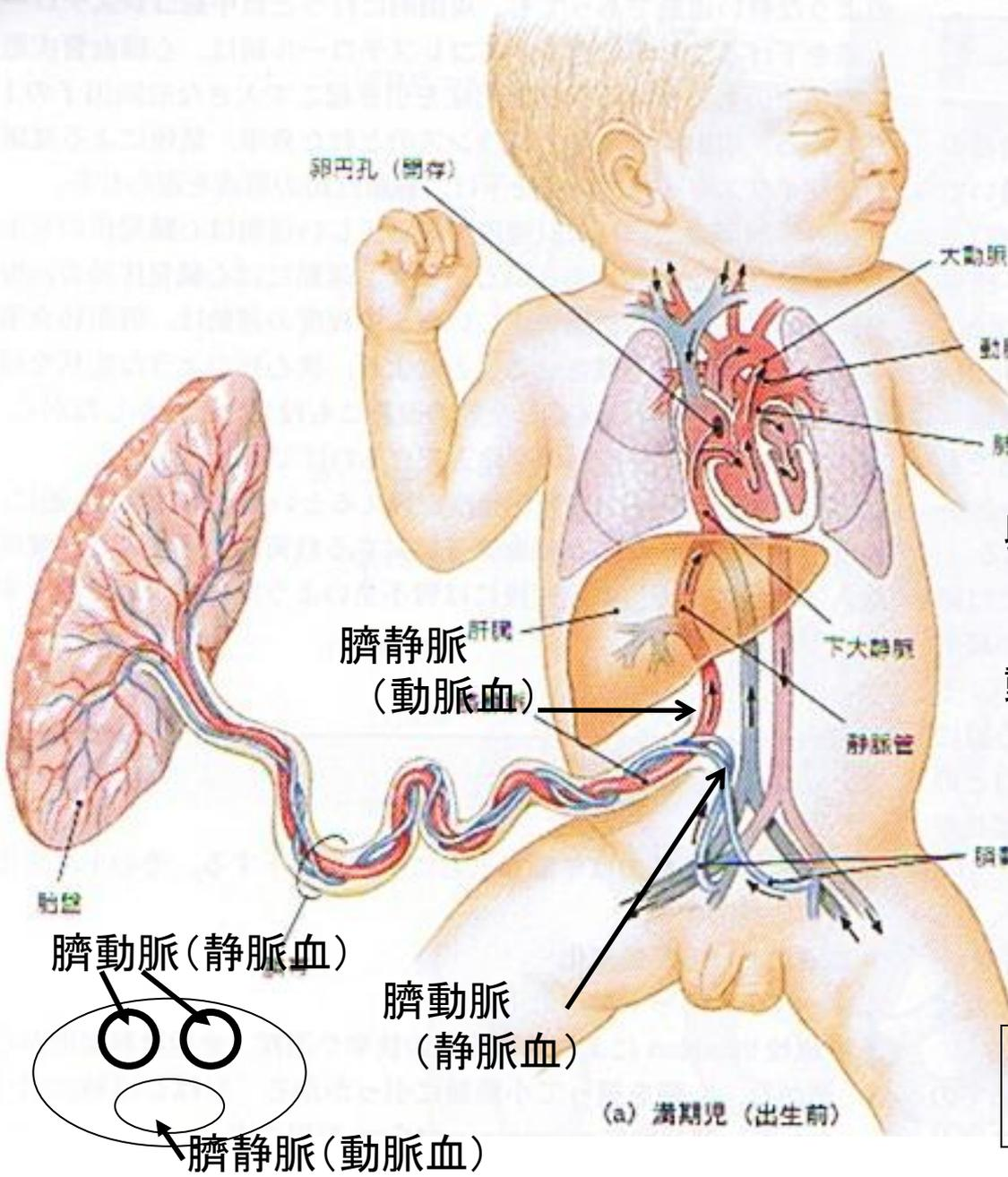

卵円孔
(右房と左房間の穴)

動脈管
(肺動脈と大動脈バイパス)

動脈血: 酸素が豊富
静脈血: 二酸化炭素が豊富

(a) 満期児 (出生前)

リンパ系



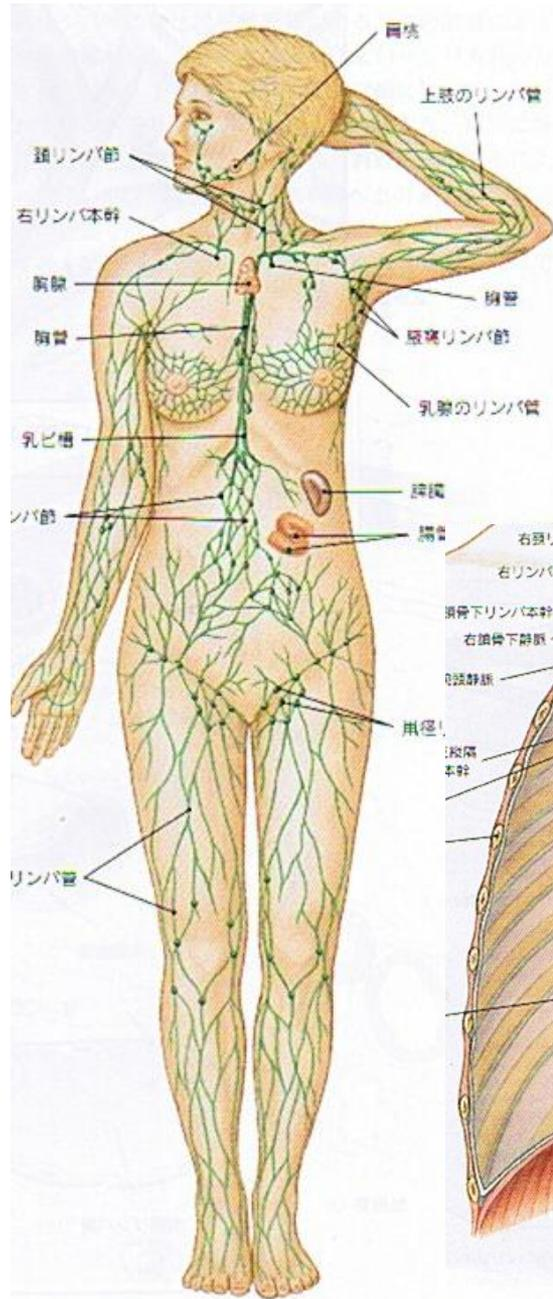

胸管

